Management of Mandibular Fractures in Kurnool General Hospital, Kurnool

Author: Dr. K. V.N. Prasad, MS. MCh (Plastic Surgery),

Asst. Professor, Dept of Plastic Surgery, Kurnool Medical College, Kurnool, AP, India Coauthor: Dr.RajaRavi, MS.MCh.

I. Introduction

- The increasing number of vehicles and the deleterious condition of roads has led to a significant increase in craniofacial trauma.
- Mandible fractures occupy the most frequent facial bone fractures.
- The mandible is a resistant bone and it takes a relatively heavy impact to fracture.
- Apart from road traffic accidents (RTA) can also be a consequence of assaults, bullet injuries, work-related accident and pathological conditions

Aim:

Management of mandible fractures at Kurnool General Hospital

II. Materials And Methods

196 Patients admitted with Mandible Fracture at Osmania General Hospital, Hyderabad for a period of 20 months i.e from September 2010 to May 2012 were analysed regarding the patients age, sex,mechanism of injury, treatment modality& post-operative complications.

III. Anatomy

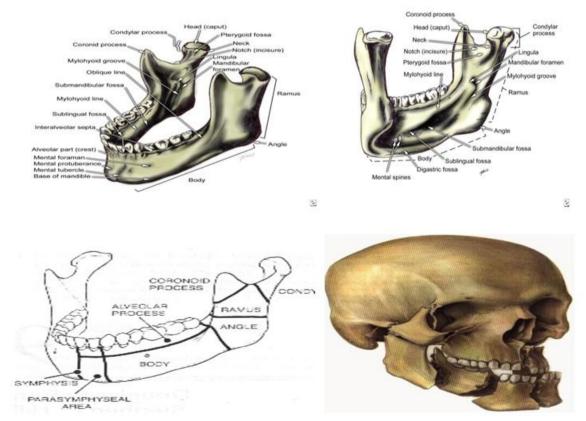

Sites Of Weakness

- Canine Socket
- Neck Of The Condyle

· Third Molar Region

Types of fracture

- Simple
- Displaced fracture
- Comminuted fracture
- Compound fracture
- Pathological fracture

Types of mandibular fractures

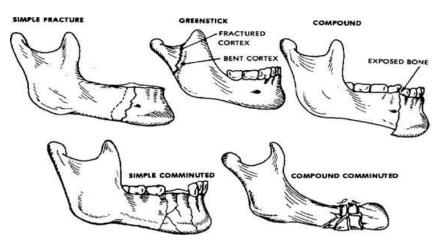

Sites of fractures

- Condyle fracture
- Angle/ ramus fracture (body fracture)
- Canine region (parasymphesial fracture)
- Midline fracture (symphesis fracture)
- Coronoid fracture (rare)

Types of mandibular fractures

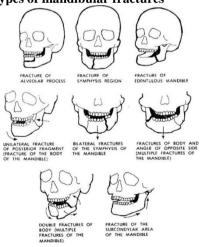

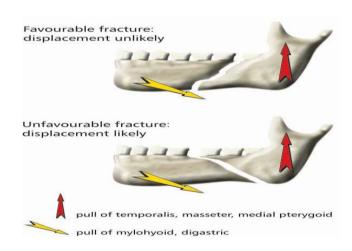

Horizontally Favorable

fractures that are directed downward and forward.

Horizontally Un Favorable

fractures running from above, downward and posteriorly

Vertically Favorable

The fracture that passes from the lateral surface of the mandible posteriorly and medially because the muscle pull tends to prevent displacement.

Vertically Unfavorable

the fracture runs from posteriorly forward and medially, displacement would take place in a medial direction because of the medial pull of the elevator muscles of mastication.

Clinical assessment and diagnosis

- History of trauma (traumatized patients with possible head injury) and facial injuries
- Clinical Examination

▶ Extra oral

Inspection (assessment of asymmetery, swelling, ecchymosis, laceration and cut wounds) Palpation for eliction of tenderness, pain, step deformity and malfunction

► Intra- and paraoral

bleeding, hematoma, gingival tear, gagging of occlussion and step deformity and sensory and motor deficiency

- The most consistent physical finding is dental malocclusion.
- It may be lateral cross bite or anterior open bite.
- Complete workup of the patients was done which included a detailed history and hematological and urine examination.
- Radiological investigation was based on the site of injury and the presenting clinical features.

Computedtomography (CT) scans were performed in cases of concomitant head injury and / or pan facial trauma cases

Radiographs

- Plain radiograph
- OPG
- Lateral oblique
- PA mandible
- AP mandible (reverse Townes)
- Lower occlusal

· CT scan

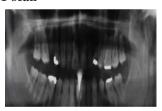

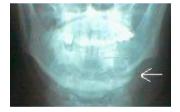

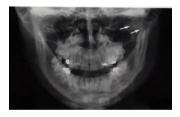

Principles of treatment

Reduction of fragments in good position Immobilization until bony union occurs These are achieved by

Close reduction and immobilization

: Close reduction and immobilization Open reduction and rigid fixation

Conservative Management

 With Undisplaced Asymptommatic Fractures, Treatment Consists Of Periodic Observation And A Mechanically Soft Diet For 3-6 Weeks.

Closed reduction

Dental wiring For Minimal displacement IMF for 3 weeks

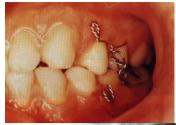

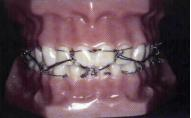

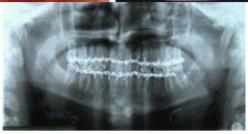

Closed Reduction

- Favourable And Mildly Displaced Fractures
- Grossly Comminuted Fractures
- Severly Atrophic Edentulos Mandible
- Fractures In Children With Developing Dentition
- Arch Bar And Imf For 3 Weeks
- We Remove Imf For 3 Weeks And Archbar After 4 Weeks And Follow The Patient For Further 2 Weeks.
- After Removal Of Imf We Start Mouth Opening Exercises And Soft Diet.
- In Condylar And Subcondylar Fractures We Remove Imf After 2 Weeks

Open Reduction And Rigid Fixation

Intra Oral Approach

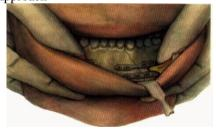

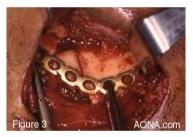

• Extra Oral Approach

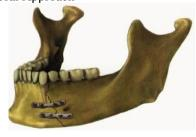

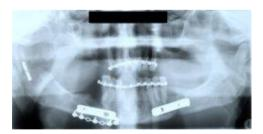

Open Reduction

- Un Favourable And Displaced Fractures
- Associated Midface Fractures
- When Imf Is Contraindicated Or Not Possible

CONTRA INDICATIONS FOR OPEN REDUCTION

- Severe Comminution And Stabilization Not Possible.
- No Soft Tissue Cover
- Too High Anesthetic Risk

IV. Results

- The Male To Female Ratio Is 7.3:1
- A Total Of 196 Patients Were Admitted Out Of Which 175 Are Male Patients And 21 Female Patients.
- Males Comprise Of 89%
- Females Comprise Of 11%

Incidence Of Sex In Mandible Fractures



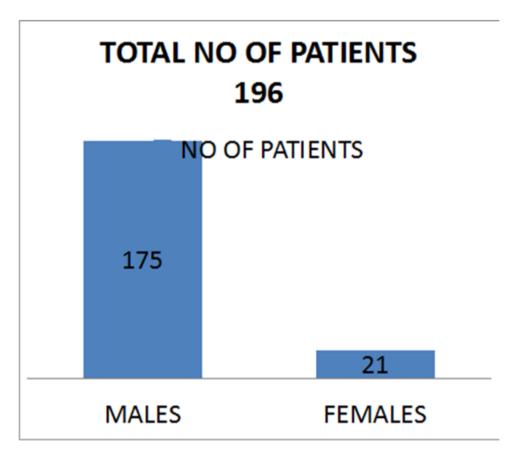

Incidence Of Age

0-10 YEARS	7
11-20 YEARS	39
21-30 YEARS	59
31-40 YEARS	47
41-50 YEARS	30
>50 YEARS	14

Percentage Of Incidence Of Age

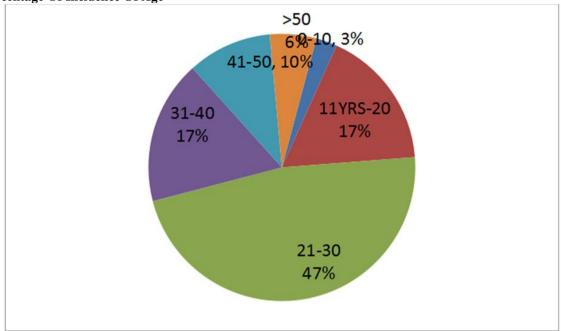

Aetiology Of Fracture Mandible

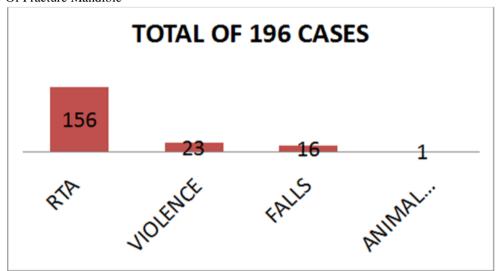

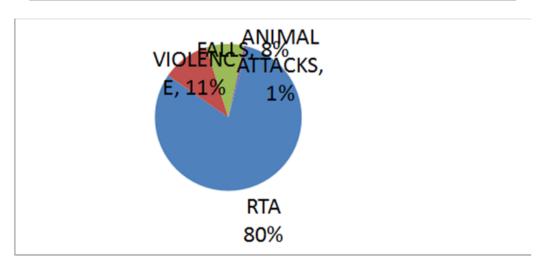

- 49 Patients Have Double Fractures
- Remaining Patients Had Isolated Fractures Of Mandible

Double Fracture

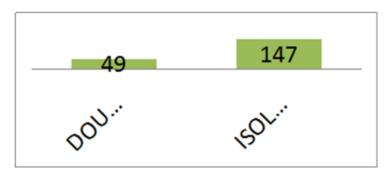

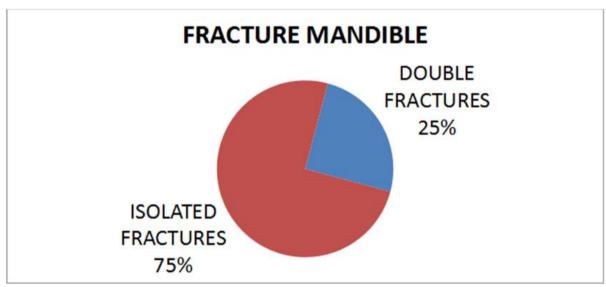

Associated Fractures

• 46 Patients Had Associated Fractures Which Includes Maxilla, Zygoma And Nasal Bones

Associated Fractures With Fracture Mandible

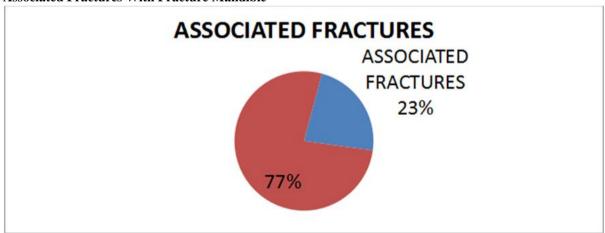

Associated Fractures With Fracture Mandible

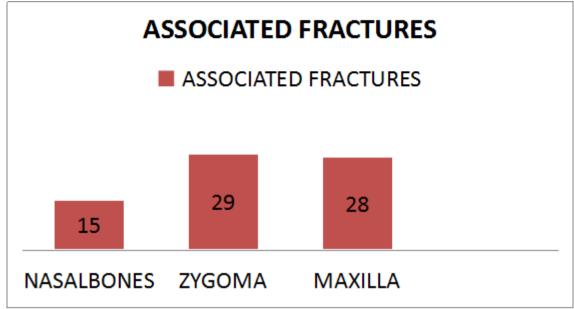

Treatment

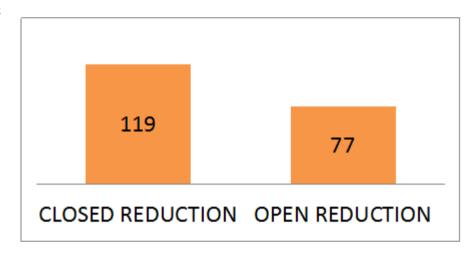

- Closed Reduction Was Done In 119
- Open Reduction Was Done In 77 Cases

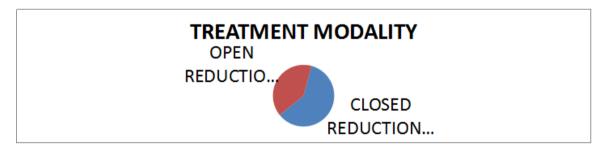

Paediatric Mandible Fractures

- Ten Patients Were Treated With Capsplinting.
- Age Group Is <10 Years
- It Includes 5.1% Of Total Cases

Total Of 7 Cases

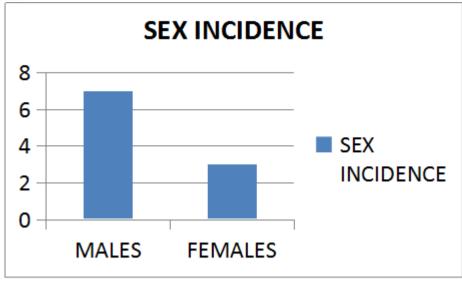

Paediatric Mandible Fractures

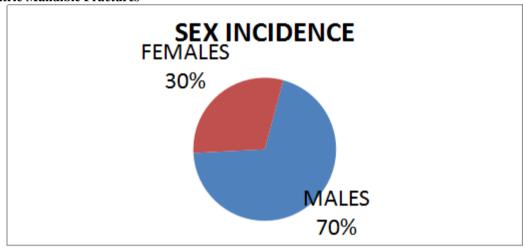

Total Of Seven Cases

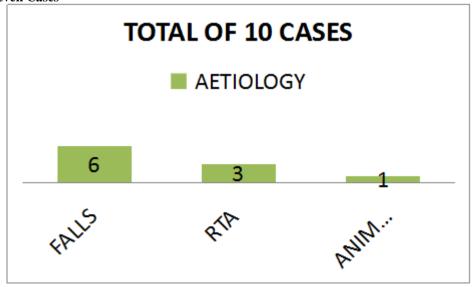

Paediatric Mandible Fractures

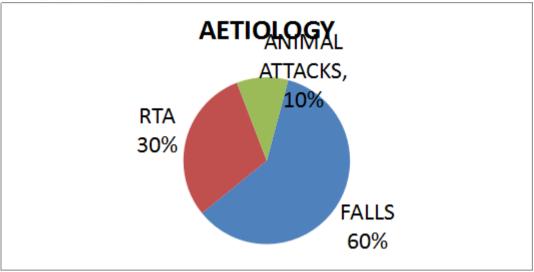

Complications

- 5 Patients Had Malocclusion.
- 4 Patients Had Exposed And Infected Implants.
- 1 Patient Had Nonunion.

Minor Complications Of Closed Reduction

- Wires and Braces used to stabilize the teeth may damage the teeth either by cutting into the crowns or by causing severe gingivitis of the roots.
- It is often difficult for patients to clean around the arch bars.
- Wires used to wire the jaws together can dig into the cheeks and gums

Minor Complications Of ORIF

- Sensory nerves or nerves to the lip can be cut, stretched, or otherwise injured resulting in numbness or paralysis
- Holes drilled for screws can injure teeth

V. Conclusion

- The canine(parasymphysis) region is the most commonly fractured mandible bone accounting for 70% of the cases.
- The 21–30 years age group is the most affected.
- Male and female ratio was 7.3:1.
- The most common cause was RTA (80%).
- Associated fractures includes 25% of cases.
- Closed reduction was the common mode of treatment.
- Malocclusion was the common complication.