# **Subperiosteal Abscess of the Orbit**

# DR. NAKKINA KUSUMANJALI, DR. VASANTHA JAMMANA

Department of Ophthalmology, Dr Pinnamaneni Siddartha Institute of Medical Sciences and Research Foundation

Date of Submission: 15-10-2021 Date of Acceptance: 30-10-2021

\_\_\_\_\_\_

#### ABSTRACT:

**BACKGROUND:** Orbital complications resulting from sinusitis has decreased with advent and use of antibiotics. Subperiosteal abscess of the orbit is the collection of pus between the periorbita and the orbital wall, usually results from paranasal sinus infection.

MATERIALS AND METHODS: Patient was subjected to Visual acuity testing with Snellen's chart, Anterior segment examination with slit lamp bio-microscopy, fundus examination with +90D lens, Intra ocular pressure with Goldmann's applanation tonometry, and contrast enhanced CT of Paranasal sinuses with orbits. The patient was planned for endoscopic endonasal drainage of the subperiosteal abscess.

**RESULTS:** Initial treatment is with admission and broad spectrum intravenous antibiotics. Over next 48hours, the swelling and redness around the left eye was increased. BCVA dropped, IOP increased, indentation of globe was present radiologically. The patient was planned for endoscopic endonasal drainage of the subperiosteal abscess. The patient was managed postoperatively with antibiotics, steroids and decongestants. Visual acuity improved from 6/60 preoperatively to 6/6.

**CONCLUSION:** Prompt and accurate diagnosis for this infrequent condition is important, because it may progress to blindness, meningitis, intracranial abscess, and death. Progression of orbital signs in Subperiostal abscess, failure of improvement after 36 to 48 hours of intravenous antibiotics warrants surgical drainage. Postoperative use of steroids can decrease edema around the optic nerve and improves vision.

**KEY WORD:** Subperiosteal abscess, periorbita, paranasal sinuses, sinusitis.

#### I. Introduction:

Orbital complications resulting from sinusitis has decreased with advent and use of antibiotics. Subperiosteal abscess of the orbit is the collection of pus between the periorbita and the orbital wall, usually results from paranasal sinus infection.

**HISTORY:** A 14 year old girl was brought to causality with painful swelling of left eye since 2days. Associated with throbbing pain and profound reduced vision. History of fever present. History of headache, nasal obstruction, postnasal drip and left sided facial pain present.

**PAST HISTORY:** History of similar nasal complaints in the past was present.

#### **EXAMINATION**

- Initial examination showed that she was afebrile.
- ON EXAMINATION OF LEFT EYE: Non-axial proptosis waspresent.
- Conjunctiva was injected and chemosed with clearcornea.
- · Ocular movements restricted in allgazes.
- · Lens: clear
- Pupil: Normal in shape and reacting tolight.

- Fundus:Normal
- RIGHT EYE wasnormal.
- BCVA was 6/60 in left eye and 6/9 in righteye.
- Intraocular pressure was 20mm of Hg in LE and 12mm of Hg inRE.
- She was admitted and treated with broad spectrum antibiotics. Intravenous ceftriaxone, metronidazole and gentamycin given.
- ENT referral was done.
- Random blood sugars were normal.
- Viral markers were negative.
- CECT of PNS with orbits done.

#### **II.** Materials And Methods:

- VA with Snellen's chart, Anterior segment examination with slit lamp bio-microscopy, fundus examination with +90D lens, IOP with Goldmann's applanation tonometry, CECT of PNS with orbits.
- Orbit and Oculoplastic surgeon opinion was taken. Surgical drainage of abscess and postoperative use of intravenous steroids along with intravenous antibiotics was advised.

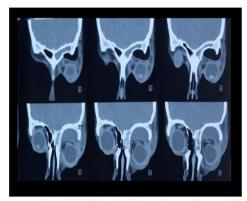

Proptosis of the left eye ball noted. Complete opacification of left maxillary, ethmoid and frontal sinuses on the left side.

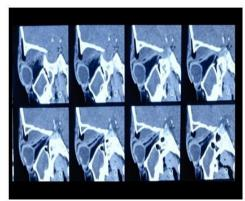

Air pocket is seen in the superior aspect. Extraconal abscess in the superiorportion

Provisional diagnosis: Subperiosteal abscess of the left orbit secondary to sinusitis.

Over next 48hours, the swelling and redness around the left eye was increased. BCVA dropped, IOP increased, indentation of globe was present radiologically.

**TREATMENT:** The patient was planned for endoscopic endonasal drainage of the subperiosteal abscess. Under general anaesthesia,

- Left middle meatal antrostomy, ethmoidectomy done.
- Medial wall of the lamina papyracea removed gently.
- Eyeball along with attached periorbita pushed laterally exposing the subperiosteal abscess which was drained and gentle irrigation performed with normal saline.
- · Sphenoidotomy done.

The patient was managed postoperatively withantibiotics, steroids and decongestants.

The vision was tested serially postoperatively inLeft eye

PRE OPVA: 6/60 POD-1: 6/24 POD-2: 6/18 POD-3: 6/12

POD-4: 6/9

POD-8: 6/6 (improved from 6/60 to 6/6).

Thepatientwasdischarged2weekspostoperativelyandwas on regular followup.

PRE OP:

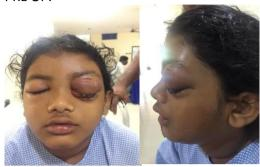

#### POST OP:



## III. Discussion:

- Subperiosteal abscess(SPA) of the orbit is the collection of pus between the periorbita and the orbitalwall.
- It usually results from paranasal sinusinfection.
- The thin lamina papyracea that separates the orbit from the ethmoid sinus allows easy and direct spread ofinfection.
- Complications of rhinosinusitis are more common in children and adolescents because of their thinner, porousbonysepta and sinus walls, open suture lines and larger vascular foramina.
- Initial treatment is with admission and broad spectrum intravenous antibiotics. If no improvement withparenteral antibiotics, surgical drainage of abscess has to be done. Surgery is often a combined procedure with an orbital surgeon and an otolaryngologist is necessary for optimal surgical management.

## **IV.** Conclusion:

Prompt and accurate diagnosis for this infrequent condition is important, because it may progress to blindness, meningitis, intracranial abscess, and death. Progression of orbital signs in Subperiosteal abscess, failure of improvement after 36 to 48 hours of intravenous antibiotics warrants surgical drainage. Postoperative use of steroids can decrease edema around the optic nerve and improves vision.

### References

- [1]. Evaluation and Management of Orbital Subperiosteal Abscess Samuel Baharestani, MD, Christopher I. Zoumalan, MD, Richard D. Lisman, M Edited by Ingrid U. Scott, MD, MPH, and Sharon Fekrat, MD, American Academy of Ophthalmology.
- [2]. Erickson BP, Lee WW. Orbital Cellulitis and Subperiosteal Abscess: A 5-year Outcomes Analysis. Orbit. 2015Jun;34(3):115-20.
- [3]. CoenraadS, Buwalda J. Surgical ormedical management of subperiosteal orbital abscess in children: a critical appraisa loft heliterature. Rhinology. 2009 Mar; 47(1):18-23.
- [4]. Gavriel H, Jabrin B, Eviatar E. Management of superior subperiosteal orbital abscess. Eur Arch Otorhinolaryngol. 2016Jan;273(1):145-50.