# Hepatoprotective Effect of Aqueous Extracts of Some Medicinal **Plant Mixtures on CCl4-Induced Liver Toxicity**

Saad Ahmed Gumaa<sup>1</sup>; Enayat M. Hassan<sup>2</sup> and Dalia M. Khalifa<sup>3</sup>

<sup>1</sup>Department of Medical Education, College of Medicine, Taif University, KSA. <sup>2</sup>Department of Food Science, Faculty of Agriculture, Cairo University, Egypt <sup>3</sup>Department of Food Science, Faculty of Agriculture, Cairo University, Egypt

Abstract: The Ginger (Zingiberofficinale), Turmeric (Curcuma Licorice rhizomes of longa), (Glycyrrhizaglabra), the bark of Cinnamon tree, (Cinnamomumzeylanicum) and the calyces of red Roselle (Hibiscus sabdariffa L.) are herbs used in this hepatoprotective studies. This study evaluates the hepatoprotective activity of water extract mixtures using carbon tetrachloride (CCl4)-induced liver injury in rats.In vitroantioxidant activity of plant water extracts was determined using DPPH. The water extractmixtures wereadministered for 10 days; on the 10thday all rats were challenged with CCl4 except control group animals. Aspartate aminotransferase (AST), alanine aminotransferase (ALT), and albumin levels were determined to prove the hepatoprotective effect. The enzyme activities were significantly increased in CCl4 treated rats. The four water extract mixtures exhibited significant (P < 0.05) protective effect against CCl4-induced hepatoxocity and nephrotoxicity by decreasing the levels of serum markers, specially AST and creatinine, respectively. On the other hand, the serum lipid profiles were slightly improved; HDL-cholesterol significantly (P < 0.05) increased in all the water extract mixtures used.

Keywords: Liver and kidney disorders, hepatoprotective activity, serum markers, CCl4, histopathology.

# I. Introduction

The liver, as a vital organ in the body, is primarily responsible for the metabolism of endogenous and exogenous agents. It plays an important role in drug elimination and detoxification. Liver damage may be caused by Xenobiotics, alcohol consumption, malnutrition, infection, anemia and medications [30]. Hepatotoxicity is defined as injury to the liver that is associated with impaired liver function caused by exposure to a drug, or another non-infectious agent [31] Hepatotoxic agents can react with the basic cellular components and consequently induce almost all types of liver lesions. Toxins and drugs are among the basic etiopathogenetic agents of acute liver failure[19] Nevertheless, chemical toxins (including acetaminophen, carbon tetrachloride, galactosamine and thioacetamide) are often used as the model substances causing experimental hepatocyte injury in both in vivo and in vitro conditions[14] Carbon tetrachloride (CCl4) is an occupational chemical reagent widely used as a solvent in insecticide industry and is correlated with high incidence of certain types of cancer [35] The hepatotoxicity of halogenated hydrocarbons, particularly CCl4, has been the subject of numerous investigations in experimental animals[41].

Free radicals in the form of reactive oxygen and nitrogen species are an integral part ofnormal physiology. Over-production of these reactive species can occur, due to oxidative stress brought about by the imbalance of the body antioxidant defense system and free radical formation. These reactive species can react with biomolecules, causing cellular injury and even death. They can lead to the development of chronic diseases such as cancers and those that involve the cardio and cerebrovascular systems [20] Despite the fact that hepatic problems are responsible for a significant number of liver transplantations and deaths recorded worldwide, available pharmaco-therapeutic options for liver diseases are very limited and there is a great demand for the development of new effective drugs. A number of studies have shown that the plant extracts having antioxidant activity protect against CCl<sub>4</sub>hepatotoxicity by inhibiting lipid peroxidation and enhancing antioxidant enzyme activity [45], [42], [21], [24], [46] and [38].

The goal of the present study was to examine the antioxidant and hepatoprotective activity of some medicinal plants water extract mixtures against oxidative stress induced by CCl<sub>4</sub> in rats.

# **II.** Material And Methods

# **Materials:**

a. Plant Materials

Plant materials were purchased from the herbal local market at in Taif governorate (rhizomes of Ginger (Zingiberofficinale), Turmeric (Curcuma longa), Licorice (Glycyrrhizaglabra), the bark of Cinnamon tree, (Cinnamomumzeylanicum) and the calyces of red Roselle (Hibiscus sabdariffa L.). All samples were

cleaned, dried, and powdered with an electrical grinder, then passed through sieve no.40 to remove the debris. The sieved powder was stored in airtight containers at room temperature.

#### b. Chemicals

- 1. All chemicals and reagents used in this study were of analytical grade.
- 2. DPPH (1, 1-DiPhenyl -2-Picryl Hydrazyl radical) was purchased from Aldrich, CompanyGermany.
- 3. The reagent kits (Bio-diagnostic systems GmbH,Germany) were purchased from local suppliers viz. Cholesterol, Triglycerides "TG", High Density Lipoprotein "HDL"-cholesterol, Alanine AminoTransferase "ALT", Aspartate Amino Transferase "AST", Albumin, Urea, Creatinine, and Uric Acid.

#### Methods:

#### a. Extraction and preparation of some beverages:

The fine powdered samples were extracted by boiling water (1 part of powder to 100 parts of water) in a stoppered flask after shaking well. They were then allowed to stand for 10 minutes to cool, then filtered for analysis. The aqueous extract was used within 12h from filtration[4].

#### b. In vitro antioxidant activity using DPPH method

The hydrogen donating ability of individual and poly-herbal water extracts were examined in the presence of DPPH stable radical according to the method described by [29]. An aliquot of 1 mL 0.3 mM DPPH ethanol solution was added to 2.5 mL solution of different plant samples and allowed to react at room temperature. After 30 min, the absorbance values were measured at 517 nm. Ethanol (1 mL) plus plant extract solution (2.5 mL) was used as a blank; DPPH solution (1 mL, 0.3 mM) plus ethanol (2.5 mL) served as negative control. The concentration (mg/mL) of the extract required to scavenge the radicals was calculated by using the percentage scavenging activities.Percentage inhibition (I %)" was calculated using the formula of [8] which utilized the absorbance of samples and controls.

#### Animals:

A total of 36 male albinos Wister rats weighing 100-120g were used for the experiments . The rats were caged individually in wire-bottom stainless steel cages and kept under normal healthy laboratory conditions. Water was consumed ad libitum at room temperature, (22-24 °C) and fed a basal diet according to that recommended by [7], for one week, before and during the experiment. After the adaptation period, rats were randomly divided into six groups (6 rats in each) and kept in standard environmental conditions (22-24 °C and 12h light /dark cycle). Then rats were subjected to the hepatoprotective activity of water extracts of Turmeric, Ginger, Cinnamon, Roselle and Liquorice mixtures against CCl4 - induced hepatotoxicity, as described by [37].

#### The rats were divided into six groups as follow:

- Group I. (g 1) served as untreated control.
- Group II.(g 2) rats were treated with hepatotoxic (CCl4).
- *Group III.* (g 3)rats were treated orally with a mixture of Turmeric and Ginger water
- $\triangleright$  extracts (1:1)
- *Group IV.*(g 4) rats were treated orally with a mixture of Turmeric, Ginger and Licorice
- *▶ extracts* (1:1:1)
- *Group V.*(g 5) rats were treated orally with a mixture of Cinnamon and Hibiscus water
- ➤ extract (1:1)

➢ Group VI.(g 6) rats were treated orally with a mixture of Cinnamon, Hibiscus and Licorice water extracts (1:1:1)

Body weight was recorded daily for ten days. On the 10th day, all animals received 1.5 ml/kg CCl4 (1:1 of CCl4 in corn oil) orally, except for rats in group 1. Biochemical parameters were estimated after 18 h of the last dose administration by fastingthe experimental animals. Blood samples were withdrawn from the eye vein.

# **III. Biochemical Analysis**

Blood samples were allowed to clot for 45 min at room temperature.Serum was separated by centrifugation at 2500rpm at 30°C for 15 min and utilized for the estimation of various biochemical parameters.Serum lipid profile i.e. Cholesterol[3],Triglycerides"TG"[16].High density lipoprotein "HDL" cholesterol[28],kidney function testsi.e.Urea[17],[49],and Uric Acid[16] ,liver function tests, i.e.serum Glutamic Pyruvic Transaminase (sGPT)orAlanine Amino Transferase "ALT" and Glutamic OxaloaceticTransaminase (GOT), or Aspartate Amino Transferase "AST"[40]. Histopathology Of The Liver:

Fresh liver samples were collected from sacrificed treated and control rats. Liver and kidney tissues were fixed in 10% neutral formalin, sectioned at 5-6  $\mu$ m and stained with hematoxylin and counterstained with eosin. Stained sections were then examined under a light microscope for deformities and damage of hepatocytes due to CCl4induced toxification and plant extracts treatments.

# **IV. Results And Discussion**

The radical-scavenging activity, measured by the molar ratio of antioxidant to DPPH radical required for 50% reduction in DPPH radical concentration at 30 min, is shown in the Table-1 and 2.

Table 1: In vitro antioxidant activity of individual medicinal plant water extractusing DPPH

Medicinal plant water extract(1g/100ml boiled water)	DPPH % inhibition Mean±SD (n=3)
Ginger	$56.47 \pm 1.74$
Turmeric	67.35 ±2.78
Licorice	73.65 ±1.28
Cinnamon	76.35 ±2.31
Hibiscus	91.20 ±0.33

Table 2: In vitro antioxidant activity of medicinal plant water extract mixturesusing DPPH

Medicinal plant water extract mixtures (1g/100ml boiled water)	DPPH % inhibition Mean±SD (n=3)
Turmeric and Ginger extracts (1:1)	$51.32 \pm 1.88$
Turmeric, Ginger and Licoriceextracts (1:1:1)	55.12± 2.14
Cinnamon and Hibiscus (1:1)	90.33± 1.55
Cinnamon, Hibiscus and Licorice (1:1:1)	93.42± 1.93

The radical scavenging activity of the individual plant water extract was decreased in the following order: Hibiscus > Cinnamon >Liquorice> Turmeric> GingerWhile the radical-scavenging activity of plant water extract mixtures decreased in the following order:Cinnamon, Hibiscus and Liquorice (1:1:1)> Cinnamon and Hibiscus (1:1)Turmeric, Ginger and Liquoriceextracts (1:1:1)>Turmeric and Ginger extracts (1:1)In this respect, [48]and [51] indicated that many herbs and spices are an excellent source of phenolic compoundswhich have been reported to show good antioxidant activity.Therefore, they may serve as natural food preservatives. However, herbs and spices usually contain essential oils which show antioxidant activity but also carry flavor.Also[15] showed that the water extracts of selected parts of the Roselle plant and BHT as standards decreased in the following order: seeds> leaves > stems > calyces > BHT

Rat groups	Cholesterol mg/dl	Triglycerides TG mg/dl	HDL-cholesterol mg/dl	LDL- cholesterol mg/dl
g 1	81.60±18.3	92.14±9.51	37.90±18.8	80.50±5.85
g 2	*146.73±13.1	107.1±8.24	*28.98±3.74	98.06±33.9
g 3	*61.60±3.21	82.14±17.0	54.95±19.1	75.83±8.13
g 4	112.7±31.7	99.99±26.7	*61.69±28.0	81.24±10.8
g 5	107.1±27.8	92.85±31.4	*68.37±27.3	74.94±8.82
g 6	131.2±15.2	105±59.7	*67.63±25.7	82.48±14.5

Table 3: Effect of various medicinal plant water extract mixtures on serum lipidprofile inCCl4treated rats

Values are expressed as mean  $\pm$  SD, (\*) Significant at P<0.05 where g1 untreated rats (Control),g2 treated with CCl4, g3 treated with mix( Turmeric + Ginger water extract 1:1),g4 treated with mix (Turmeric +Ginger +Licorice 1:1:1),g5 treated with mix ( Cinnamon+ Roselle 1:1) g6 treated with mix ( Cinnamon+ Roselle+Licorice 1:1:1)

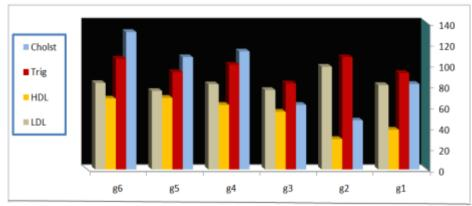

Fig 1: Effect of various medicinal plant water extract mixtures on serum lipid(mg/dl)profile in CCl4 treatedrats.

Results in table (3) and Fig.(1) revealed that serum cholesterol, triglycerides and LDL cholesterolincreased while HDL cholesterol decreased in CCl4 intoxicated rats group compared with control group (P<0.05). Combination of ginger with turmeric in CCl4 treated rats (g2) showed significant decrease in serum cholesterol level (P<0.05) comparing with CCl4 intoxicated group (g2). It is clear that the plant water extract combinations of all treated rat groups used in thestudy increased the HDL-cholesterol level. Water extract combinations of groups 4, 5 and 6 recorded significant increase HDL-cholesterol level comparing with CCl4 intoxicated group (g2).

The hyperlipidemic effect of CCl4 noticed in the serum of CCL4 intoxicated group, might suggest enhanced lipogenesis. Since cholesterol and triglycerides were increased significantly. The observed hyperlipidemia might reflect the impairment of liver cells to metabolize lipids and reduced transformation of cholesterol to bile acid and excretion. In the present study, ginger and turmeric water extract combination reduced serum cholesterol level. These results are in agreement with [43] and [9] who reported that ginger acts as a hypolipidemic agent in cholesterol fed rabbits. Also, [18] observed that cholesterol synthesis was inhibited by some ginger extract derived metabolite, or by secondary mediator.

[ 39] stated that oral administration of a turmeric extract inhibited LDL oxidation and had hypocholesterolemic effects in rabbits with experimental atherosclerosis.

In this respect, [5] demonstrated that pretreatment with different herbal extracts provided various levels of protection against the hepatocellular damage resulting from administration of CCl4

Rat groups	Urea mg/dl	Creatinine mg/dl	Uric acid mg/dl
g1	33.63±13.69	0.95*±0.33	1.20±0.37
g2	52.49±26.94	*1.92±0.16	1.70±0.45
g3	42.27±28.01	*0.95±0.31	1.78±0.25
g4	29.60±11.60	*1.19±0.44	2.07±0.51
g5	45.70±6.29	*0.90±0.48	1.97±0.34
g6	45.26±24.36	*0.80±0.05	2.05±0.38

 Table 4: Effect of various medicinal plant water extract mixtures on serum urea, creatinine and uric acid in

 CCl4treated rats

\*Values are expressed as mean  $\pm$  SD; (\*) Significant at P<0.05. Where g1 untreated rats (Control), g 2 treated with CCl4, g3 treated with a mixture (Turmeric + Ginger 1:1),g4 treated with a mixture (Turmeric + Ginger + Licorice 1:1:1),g5 treated with a mixture (Cinnamon+ Roselle 1:1) g 6 treated with a mixture (Cinnamon+ Roselle+Licorice 1:1:1).

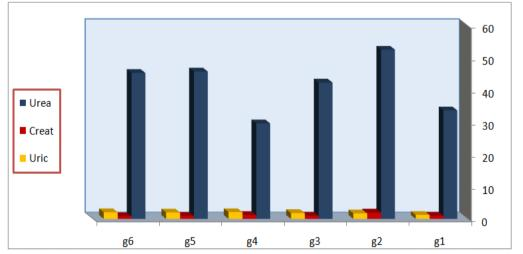

Fig (2):Effect of various medicinal plant water extract mixtures on serum urea (mg/dl),Creatinine( mg/dl) and Uric Acid(mg/dl) in CCl4- treated rats

The presented data (Table 4 and Fig 2) showed that administration of CCl4 to rats caused a significant increase in urea ,creatinine, and uric acid compared with control group .Moreover, concomitant administration of plantwater extract and CCl4 to rats caused a significant decrease in uric acid, urea and creatinine level compared to CCl4 group except in case of uric acid which showed an increase in all treated rat groups. Administration of herbal water extracts caused significant decrease in serum creatinine level versus the control group.

In this respect, the presence of abnormally high levels of urea, uric acid and creatinine in serum are possible indicators of hepatic and/or kidney injuries induced through CCl4 treatment[32]. The serum creatinine level does not rise until at least half of the kidney nephrons are damaged or destroyed [10]. [25] reported that chronic renal injuries and urea elevations developed in rats after CCl4 intoxication. The present study revealed that administration of water extracts significantly restored the levels of creatinine in serum. Similar investigations were also documented that different plant extracts significantly recovered the renal injuries induced through CCl4 intoxication [32]. The protective effects plant water extract mixtures against the CCl4-induced renal injury could beattributed to its high levels of polyphenols and otherantioxidants like flavonoids.

Rat groups	GPT(ALT) (IU/L)	GOT(AST) (IU/L)	Albumin(ALB) (g/dL)
g1	59.25±25.30	98.50±33.55	1.76±1.01
g2	90.00±17.50	*115.2±3.774	*2.27±1.35
g3	66.25±20.80	*86.50±10.66	3.34±0.81
g4	72.25 ±33.00	*89.50±6.80	2.21±0.29
g5	70.75±9.70	*90.75±17.34	1.82±0.65
g6	71.75±13.70	*88.50±10.37	*3.72±0.15

 Table 5: Effect of various plant water extract mixtures on serum enzymes GPT,GOT, and albuminin

 CCl/tracted rate

\*Values are expressed as mean  $\pm$  SD, (\*) Significant at P<0.05. Where g1 untreated rats (Control), g2 treated withCCl4, g 3 treated with mix (Turmeric + Ginger water extract 1:1),g4 treated with mix (Turmeric +Ginger + Liquorice 1:1:1),g5 treated with mix (Cinnamon+ Roselle 1:1), g6 treated with mix (Cinnamon+ Roselle+ Liquorice1:1:1)

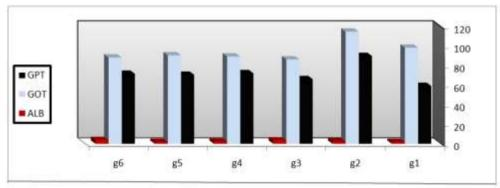

Fig(3):Effect of various plant water extract mixtures on serum enzymes GPT,GOT, and albumin in CCl4 treated rats.

Results in Table5 and Fig 3 showed the effect of different treatments of polyherbal water extracts on serum liver enzymes activity. Values were expressed as mean  $\pm$  SD, and (\*) significant at P<0.05. Change in GOT was significant at P<0.05.in g2vs. g3,g4, g5, g6. Albumin was significant at P<0.05 for g2vs. g6. Nosignificant difference in serumGPT activity wasnoticed in animals treated with poly herbal extracts in comparison with CCl4 control group. On the other hand, animals treated with the four poly-herbalpreparations revealed asignificant decrease (P<0.05) in GOT activity compared with CCl4 control group. Animals treated with the control, whileanimal'sintake plant water extract mixtures containing Roselle+Cinnamon +Liquorice(Group 6) showed a significant increase (P<0.05) in albumincompared withCCl4treated group.

As shown in Table (5) and Fig.3, the activities of GOT and GPT in the serum increased significantly in CCl4 intoxicated group. The study revealed that acute CCl4 intoxication resulted in a decrease in serum albumin contents. Similar findings were recorded in liver diseases [47] .[44] reported that albumin was the most abundant plasma protein produced by hepatocytes; its depreciation usually reflects decreased hepatic synthesis. This fall is often attributed to hepatic impairment of albumin with the urine , as well as significant increase in the activities of serum liver transaminase enzymes (GOT and GPT) of CCl4 treated group were noticed. These effects may reflect hepatocellular damage. [6]used poly-herbal formulation YAK samples on paracetamol induced liver toxicity, and reported significant increase in serum levels ofsGOT, sGPT, GGT and ACP.A similar effect, using *Carissa carandes* L. root extract against CCl4 and paracetamol induced toxicity, was reported by [24] , where serum marker enzymes were decreased as well as bilirubin.

# Hepatoprotective Effect of Aqueous Extracts of Some Medicinal Plant Mixtures on Ccl4-Induced

[36] studied the induced hepatotoxicity of Amorphophalluspaeoniifolius methanol and aqueous extracts on rats and reported significant reduction in sGPT, sGOT, sALP and bilirubin. Similar findings were reported by [34]using some extracts on paracetamol induced toxicity. Animal studies have demonstrated Turmeric's hepatoprotective effects from a variety of hepatotoxic insults, including carbon tetrachloride [13] and [33] in rats with CCl4-induced acute and sub-acute liver injury, Curcuminadministration significantly decreased liver injury in test animals compared to control. The reduction of GOT and GPT activities by the plant water extracts is an indication of repair of hepatic tissue damage induced by CC14. In accordance with those obtained by [22] whofound that serum transaminases returned to normal with the healing of hepatic parenchyma and regeneration of hepatocytes. The ethanolextract induced suppression of the increased ALT and AST activities Thus, administration of ethanol, or aqueous extracts of cinnamon revealed hepatoprotective activity against the toxic effect of CCl4, which was also supported by histological studies.[27] showed that Hibiscus sabdariffa dried flowers extract had a protective effect against liver damage (fibrosis) induced by CCl4. Concentrations of dried flower extracts of Hibiscussabdariffa 1-5% was given for 9 weeks, whereas induction of CCl4 was carried out for 7 weeks. They added that the Roselle extract could reduce liver damage including steatosis and fibrosis. while also lowering plasma level of aspartate aminotransferase (AST or GOT) and Alanine aminotransferase (ALT or GPT), and restore glutathione content decreased and inhibit lipid peroxidation productduring CCl4 administration. *Hibiscus sabdariffa* was also relatively non-toxic with LD50> 5000 mg/kg BW [2].

# V. Histopathological Changes For Liver And Kidney

# a. Histopathological changes of liver

A photomicrograph of control liver g1 tissue (Plate L1) showed normal arrangement of the hepatic cords around the central vein with red blood cells within the hepatic sinusoids and normal Kupffer cell number and location. Liver tissue of group 2 (Plate L2): animal (+ Control) showed somewhat symmetrically dilated and congested central vein with ballooning degenerated pericentral hepatocytes containing intracytoplasmic vacuolesand a perivenular mononuclear inflammatory cell infiltration. The peripheral hepatocytes showed a pinkish granular cytoplasm and vesicular nuclei.

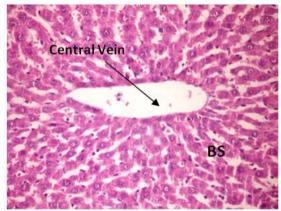

Plate L1. Liver of control group g1, untreated rat showing the normal histological structure of hepatic lobule (H and E X400).

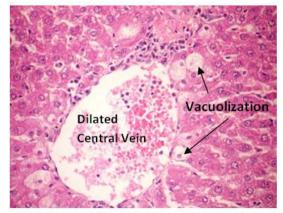

**Plate L2.** Liver of rat from CCl4 group g2(+control) showing cytoplasmic vacuolization of hepatocytes and oval cells hyperplasia (H and E X400)

Liver tissue of rats given a water extract of Turmeric: Ginger (1:1) mixture in group 3 (Plate L3) and Turmeric: Ginger: Licorice (1:1:1) mixture of group 4 (Plate L4) animal showing dilated congested central vein with Kupffer phagocytic cell hyperplasia and disruption of the hepatocytic cords. On the other hand the animal hepatic tissues of groups 5 and 6 (Plates L5 and L6) showing a normal callipered central vein. The central and peripheral hepatocytes showed pinkish cytoplasmic granules and vesicular nuclei. The Kupffer phagocytic cells were proliferated.

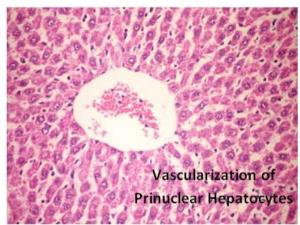

Plate L3. Liver of rat from group g3 showing Kupffer cells activation (H and E X400).

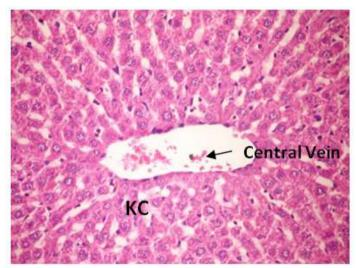

**Plate L4.** Liver of rat from group g4 showing Kupffer cells activation and dilatation of hepatic Sinusoids (H and E X400).

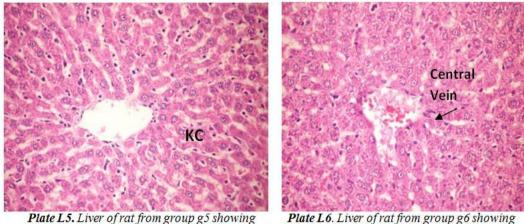

Plate L5. Liver of rat from group g5 showing Kupffer cells activation (H and EX400).

Kupffer cells activation (H and E - X400).

# Hepatoprotective Effect of Aqueous Extracts of Some Medicinal Plant Mixtures on Ccl4-Induced

It could be concluded that hepatoprotected groups g3,g4,g5and g6 had less pathological changes than the intoxicated group 2 and also, the activity of the reticulo-endothelial system inside the liver (Kupffer cells) was much more prominent in the hepatoprotected groups than in the unprotected group g2.

Histological results reported in the current study confirmed the biochemical results and indicated that CCl4 induced severe histological changes in the hepatic tissues. Similar histological changes in the liver have been documented previously [11,12]. The acute hepatotoxic effects induced by CCl4 administration were confirmed histopathologically, revealing extensive hepatocellular degeneration and necrosis, fatty changes, inflammatory cell infiltration, congestion, and sinusoidal dilatation. It could be observed that treatment with medicinal plant water extract mixtures (MPWEM) used under this study effectively protected rats against CCl4-induced hepatic toxicity. Treatment with (MPWEM) prevented the necrosis and the other histopathological changes induced by CCl4 toxicity.

# a. Histopathological changes of kidney

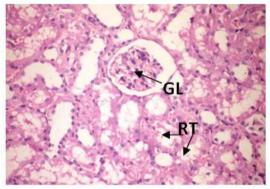

**Plate K1.**Kidney of -control g1, untreated rat (control+) showing the normal histological structure parenchyma (H and E X400).

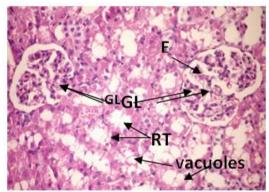

Plate K 2. Kidney of rat from group g2 showing vacuolization of epithelial lining of renal renal tubules RT and endothelial lining glomerular tufts(GL)(H and E X400).

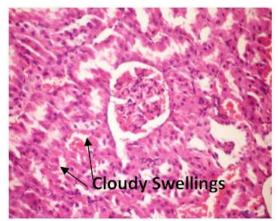

Plate K 3. Kidney of rat from group g3 showing congestion of glomerular tuft and intertubular blood vessels (H and E X400)

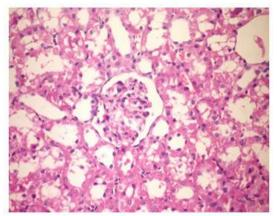

Plate K 4. Kidney of rat from group g4 showing minute vacuolization of epithelial liningtubules and endothelial lining renal glomerular tuft (H and E X400).

As shown in the above photomicrographs, CCl4 renal intoxication was associated with severe glomerular and tubulo-interstitial necrosis which was characterized by hydropic degeneration of the glomerular and tubular cells with complete obliteration of the tubular lumen (from hydropic degeneration and tubular casts) (Plate K1) when compared to normal rat kidney (Plate K6). However, oral pretreatments with medicinal plant water extract mixtures (MPWEM) ameliorated renal histological lesions (Plates K2 to K6) with the least change in renal architecture.Literature has shown medicinal plants with nephron-protective properties to mediate their protection via antioxidant and/or free radical scavenging activities due to the high concentration of alkaloids, flavonoids and phenolic compounds they contain [1].Equally, saponins have been reported to protect liver and kidneys against carbon tetrachloride intoxication [23].In conclusion, the present study demonstrated that aqueous extract of some medicinal plant water extract had a preventive effect in CCl4-induced liver damage. However, it is necessary to determine other parameters such as oxidative stress markers and molecular biology assays to confirm our findings.

#### Acknowledgement

The authors are greatly indebted to Professor Mostafa M. Farag, College of Medicine, Taif University for his help with biochemical tests and his valued comments on the manuscript, thanks also extend to Professor AhmedElrasheedy, College of Medicine, Taif University for his help with histopathology photomicrographs interpretation.

#### References

- [1]. Adeneye, A.A. and Benebo, A.S. (2008).Protective effect of the aqueous leaf and seed extract of *Phyllanthusamarus* on gentamicinand acetaminophen-induced nephrotoxic rats. Journal of Ethno pharmacology, 188: 318-323
- [2]. Ali, B.H., Al-Wabel, N., and Blunden, G., (2005). Phytochemical, pharmacological and Toxicological Aspects of *Hibiscus* sabdariffa L : a Review, Phytotherapy research, 19 (5) : 369-375.
- [3]. Allain, C.C., Poon, L.S., Chan, Richland, W. and Paul, C.F. Enzymatic determination of total cholesterol. Clinical chemistry, 1974; 20:470-474
- [4]. Al-Razzuqi R AM, Al-Hussaini JA, Al-Jeboori AA (2011).Protective effect of Nigella sativa against carbon tetrachlorideinduced acute liver injury in experimental rabbit models. Int. J. Green. Pharm., 5:198-200.
- [5]. Amer, M. A. (2003): The efficacy of *Ginkgo biloba* extract in ameliorating carbon tetrachloride-induced acute hepatic toxicity in adult male albino rats. J. Egypt Ger. Soc. Zool. Comparative physiology, 40(A): 185-200
- [6]. AnkurPatel, Jothi Lakshmi, Hari Venkatesh.K.R., Suresh Janadri, Manjunath PM, Prakash T.
- [7]. Hepatoprotective effect of polyherbal formulations on paracetamol induced liver toxicity in rats.J.Res.Ayurvida Pharm. 7(Suppl 1) January 2016.
- [8]. AOAC (2005).OfficialMethods of Analysis of the Association of Official Analysis Chemists, Revision I, International 18th Ed, Gaithersburg, Maryland 208 77-2417, U.S.A.
- [9]. Asokkumar, K.; Umamaheswari, M.; Sivashanmugam, A.T.; Subhadradevi, V.; Subhashini, N. and Ravi, T.K. (2009). Free radical scavenging and antioxidant activities of *Glinusoppositifolius* (carpet weed) use different in vitro assay systems. Pharm. Biol, 47(6), 474–82.
- [10]. Bhandari, J.N. Sharma, and R. Zafar, "The protective action of ethanolic ginger (*Zingiberofficinale*) extract in cholesterol fed rabbits," Journal of Ethnopharmacology, vol. 61, no. 2, pp. 167–171, 1998.
- [11]. Bhattacharya, H., Lun, L., Gomez, R. (2005): Biochemical effects to toxicity of CCl4 on rosy barbs (*Puntiusconchonius*). Our Nature 3:20–25.
- [12]. Bilgin, H.M.;Atmaca, M.;Obay, B.D.; Özekinci, S.; Tas-demir, E. and Ketani, A.(2011).Protective effects of coumarin and coumarin derivativesagainstcarbon tetrachloride-induced acutehepatotoxicity in rats.ExpToxicolPathol; 63:325-30.
- [13]. Çetin, E.; Kanbur, M.; Çetin, N.; Eraslan, G. and Atasever, A. (2011). Hepatoprotective effect of ghrelin on carbon tetrachlorideinducedacute liver injury in rats. Reg Peptides; 171:1-5.
- [14]. Deshpande UR, Gadre SG, Raste AS, et al. Protective effect of turmeric (*Curcuma longa L.*) extract on carbon tetrachloride-induced liver damage in rats.Indian J ExpBiol1998;36:573-577.

- [15]. Domenicali M, Caraceni P, Giannone F, Baldassarre M, Lucchetti G, Quarta C et al. A novel model
- [16]. of CCl4-induced cirrhosis with ascites in the mouse. J Hepatol 2009; 51:991-9.
- [17]. Esa N.M. \*, IsmaiF.A.I, Yee C.L. Antioxidant activity in different parts ofroselle(*Hibiscus sabdariffa* L.) extracts and potential exploitation of the seeds Food Chemistry122 (2010) 1055–1060
- [18]. Fossati, P. and Prencipe,L.(1982). Serum triglycerides determined colorimetrically with an enzyme that produces hydrogen peroxide. Clinical chemistry,28(10):2077-80.
- [19]. Fawcett, J.K. and Scott, J.E. (1960). A rapid and precise method for the determination of urea. J Clin Pathol., 13:156-159
- [20]. Fuhrman, M. Rosenblat, T. Hayek, R. Coleman, and M. Aviram. "Ginger extract consumption reduces plasma cholesterol, inhibits LDL oxidation and attenuates development of atherosclerosis in atherosclerotic, apo-lipoprotein E-deficient mice," Journal of Nutrition, vol. 130, no. 5, pp. 1124–1131, 2000.
- [21]. Grattagliano I, Bonfrate L, Catia VD, Wang HH, Wang DQH, Portincasa P. Biochemical mechanisms in drug-induced liver injury. World J Gastroenterol 2009;15:4865-76.
- [22]. Gurdip S, Marimuthu P, Catalan C, de Lampasona MP. 2004. Chemical, antioxidant and antifungal activities of volatile oil of black pepper and itsacetone extract. J Agric Food Chem 84(14):1878–84.
- [23]. Heibatollah S., Nikbakht M.R., GhaitasiIzadpanah and Sabzali S. (2008). Hepatoprotective effect of *Cichoriumintibuson*on CCl4 induced liver damage in rats. African Journal of Biochemistry Research Vol.2 (6), pp. 141-144.
- [24]. James, G.W.L. and Pickering, R.W. (1976). The protective effect of a novel compound RU-18492 on galactosamine induced hepaptotoxicity in rats. Drug Research, 26:2197–2199.
- [25]. Jeong, T.C.; Kim, H.J.; Park, J.; Ha C.S.; Park, J.D.; Kim, S. and Roh, J.K. (1996). Protectiveeffects of redginseng saponins against carbon tetrachloride induced hepatotoxicity in Sprague-Dawley rats.PlantaMedica, 63:136–140.
- [26]. Karunakar H. and Arun B.J. (2009). Hepatoprotective effect of *Carissa carandes* L.rootextractagainst CCl4 and paracetmol induce hepatic oxidative stress. Indian Journal of Experimental Biology Vol. 47, Augus 2009, pp. 60-667.
- [27]. Khan, M.R., Ahmed, D. (2009): Protective effects of Digeranuricata (L.) Mart. on testis against
- [28]. oxidative stress of carbon tetrachloride in rat. Food ChemToxicol 47, 1393-1399.
- [29]. Lee WM. Hepatitis B virus infection.N Engl J Med 1997; 337: 1733-1745
- [30]. Liu, J.Y., Chen, C.C., Wang, W.H., Hsu, J.D., Yang, M.Y and Wang, C.Y., 2006, The Protective Effect of *Hibiscus sabdariffa* extract on CCl4 Induced Liver Fibrosis in Rats, Food ChemToxicol, 44 (3): 336-343.
- [31]. Lopez-virella,M.F.;Stone, P.G. and Colwell,J.A.(1977). Serum high density lipoprotein in patients. Clinical Chemistry,23(5):882-884.
- [32]. Mensor, L.L.; Menezes, F.S.; Leitao, G.G.; Reis, A.S; dos Santos, T.C.; Coube, C.S. and Leitao S.G. (2001). Screening of Brazilian plant extracts for antioxidant activity by the use of DPPHfree radical method. Phytother. Res., 15:127-130.
- [33]. Mroueh M, Saab Y, Rizkallah R. Hepatoprotective activity of *Centauriumerythraea* onacetaminophen-induced hepatotoxicity in rats.Phytother Res 2004;18:431-3.
- [34]. Navarro VJ, Senior JR. Drug-related hepatotoxicity. N Engl J Med 2006;354:731-9.
- [35]. Ogeturk, M.; Kus, I.; Colakoglu, N.; Zararsiz, I.; Ilhan, N. and Sarsilmaz, M. (2005). Caffeicacid phenethyl ester protects kidneys against carbon tetrachloride toxicity in rats. J Ethnopharmaco, 197:273-280.
- [36]. Park, E.J.; Jeon, C.H. and Ko, G. (2000). Protective effect of curcumin in rat liver injury induced by carbon tetrachloride. J. Pharm Pharmacol; 52:437-440.
- [37]. Parmer S.R., Patel H.V., Kiran K. (2010). Hepatoprotective activity of some plant extractsagainst paracetamol induced hepatotoxicity in rats. Journal of Herbal Medicine and Toxicology 4 (2) 101-106.
- [38]. Petrelli, G. ;Seipi, G. ; Miligi, L. and Venis, P. (1993) : Solvents in pesticides. J. Environ. Health, 19 : 63-65.
- [39]. Pramod J.H., Pournima A.S., Siddhalingesh G.P., Yuvaraj D.M., and Ajay S.K. (2012). Hepatoprotective activity of *Amorphophalluspaeniifolius* tubers against paracetamol-induced liver damage in rats. Asian Pacific Journal of Tropical Biomedicine (2012),238-242.
- [40]. Qadrie Z. L, Anandan R., Beena J, and Ashraf.H. Liver Protective Activity of *Indoneesiellaechioides* against Carbon Tetrachloride (CCl4)-Induced Hepatotoxicity In Rats Pharmacologyonline2: 416-429 (2011).
- [41]. RajibAhsan (2009). Hepatoprotective activity of methanol extract of some medicinal plants against CCL4-induced hepatotoxicity in rats. ISSN 1450- 216 X Vol. 37 No.2 (2009), pp. 302-310.
- [42]. Ramirez-Tortosa MC, Mesa MD, Aguilera MC, et al. Oral administration of a turmeric extract inhibits LDL oxidation and has hypocholesterolemic effects in rabbits with experimental atherosclerosis. Atherosclerosis 1999;147:371-378.
- [43]. Reitman, S. and Frankel, S. (1957). Colorimetric determination of serum transaminase. Ane. J. Clin. Path., 28: 56-63.
- [44]. Rousar T, Kucera O, Krivakova P, Lotkova H, Kandar R, Muzakova V, et al. Evaluation of oxidative status in acetaminophen treated rat hepatocytes in culture. Physiol Res 2009;58:239-46.
- [45]. Shahjahan M, Sabitha KE, Jainu M, Devi CSS. Effect of Solanumtrilobatum against carbon tetrachloride induced hepatic damage in albino rats. Indian J Med Res 2004;120:194-8.
- [46]. Sharma, I.; Gusain, D. and Dixit, V. P. (1996). Hypolipidemic and anti atherosclerotic effects of Zingiberofficinalein cholesterol fed rabbits. Phyto. Res., 10: 517-518.
- [47]. Sherlock, S. and Dooley, J. (1993).Diseases of the liver and biliary system 9th Ed. Oxford: Blackwell Scientific Publications, London P. 17-32
- [48]. Sheweita SA, El-Gabar MA, Bastawy M. Carbon tetrachloride-induced changes in the activityof phase II drug-metabolizing enzyme in the liver of male rats: role of antioxidants. Toxicology2001;165:217 24.
- [49]. Sreelatha S., Padma P.R., Umadevi M. (2009). Protective effect of *Coriandrumsativum* extracts on carbon tetrachloride- induced hepatotoxicity in rats. Food and Chemical Toxicology 47 (2009) 702-708.
- [50]. Tanaka, K.; Sakal, H.; Hashizume, M. and Hirohata, T. (1998). A long term follow-up study on risk factors for hepatocellular carcinoma among Japanese patients with liver cirrhosis. Jpn. J. Cancer Res., 89:1241-1250.
- [51]. Teissedre, P., & Waterhouse, A.(2000).Inhibition of oxidation of human low-density lipoproteins by phenolic substances in different essential oils varieties. Journal of Agricultural and Food Chemistry, 48, 3801–3805.
- [52]. Tietz, N.W.(1986). Textbook of clinical chemistry. WB Saunders, Philadelphia, pp.1271-1281
- [53]. WorldHealth Organization. Hepatitis B: WHO fact sheet 204, 2000 http://www.who.int/mediacentre/factsheets/fs204/en/
- [54]. Zheng, W., & Wang, S. (2001). Antioxidant activity and phenolic composition in selected herbs. Journal of Agricultural and Food Chemistry, 49, 5165–5170.